A.B.E. & C. TRUST'S
**AL BADAR RURAL DENTAL COLLEGE &
HOSPITAL, GULBARGA**



Certificate

This is to certify that,

Mr./ Miss. / Mrs. ✓ SADLYA KHANEM.....

has completed the required work in the Department of
Periodontology during his / her clinical posting in IIIrd & final B.D.S.

Course the Year 2020 - 2021

Signature of

Lecturer

Signature of

Head of the Department

PRINCIPAL
Al-Badar Rural Dental College
& Hospital, KALABURGI

CASE HISTORY AND CLINICAL EXAMINATION

Name : Nikhil

Date.....

Age : 32

Sex : M

O.P.D.No.: AL-186

Occupation : ~~mask mill~~

Address : Mask mill

Chief Complaint

Pt. No pain in the lower front region of jaw since 1 week.

H/O Present Dental complaint

Pt. give no pain in the same region which is continuous in nature, lancinating & relieve on itself.

Medical History

N.R.N.

Past Dental History

Pt. visit

Personal History

i) Deleterious habits :

Bruxism/ Mouth breathing / tongue thrusting

ii) Habits

Smoking / Alcohol / Pan chewing / Tobacco since 10-12 yrs 3-4 cigarettes

iii) Brushing habits :

Brush with : Paste

Method of brushing : Non

Frequency : Once

Duration : 1 min

Time for change of Brush : 1-2 mon

EXTRA ORAL EXAMINATION :

i) Symmetry of face

ii) Lymph glands : Palpable / tender

iii) Temporomandibular joint.

iv) Profile :

J MBO


PRINCIPAL
Al-Badar Rural Dental College
& Hospital, KALABURGI

INTRA ORAL EXAMINATION

Buccal Mucosa : -

Tongue : *Bluish discol*

Hard palate :

Floor of mouth

} *NAD*

DENTAL STATUS

i) No. of teeth present : $\begin{array}{c} 4-11-1 \\ 7-11-3 \end{array} 4, 5, 6, 7$

ii) Dental caries : *47, 36, 37, 35, 17, 24*

iii) Wasting diseases :

Attrition : *41, 31, 33*

Abrasion : -

Erosion : -

iv) Plunger cusp :

v) Food Impaction :

vi) Over fillings :

vii) Hypersensitivity : *42*

} *NAD*

OCCLUSION :

Type of malocclusion : *Class 2 malocclusion*

overjet :

Cross bite :

Fremitus test :

overbite :

open contacts :

crowding :

} *NAD*

TMJ/Parafunctional habits :

Bruxism - Clenching - Wear facets

ORAL HYGIENE STATUS :

16	11	26
1	1	1
2	1	2
46	31	36

DI - S

16	11	26
1	0	1
0	2	0
46	31	36

CI - S

OHI - *1.93*

Status : *Poor*

INTRA ORAL EXAMINATION

- 1) Gingival Bleeding :- (on probing)
- 2) Colour :-
- 3) Consistency :-
- 4) Surface Texture :-
- 5) Position :-
- 6) Gingival Contour & Form :-
- 7) Gingival Enlargement :-

Maxillary Teeth			Mandibular Teeth		
Rt Post	Ant	Left Post	Rt Post	Ant	Left Post
—	Present	—	—	—	—
—	Red	—	—	—	—
Soft	—	—	Soft	—	—
Dimin- shippin	lon of stippin	Dimin- shippin	—	—	—
Below	—	—	Below	—	—
Bulged	—	—	Pond & shunt	—	Gulged
Absent	Present	Abs-	—	—	—

- 8) Width of attached gingiva :- $< 1 \text{ mm}$.
adequate - Inadequate
- 9) Tension Test :- +ve.
- 10) Suppuration :-
- 11) Halitosis :- Present
- 12) Frenal Attachment :- Mucous

PERIODONTAL STATUS :

CAL																
Furcation																
Mobility																
Probing Pocket Depth																
Total Number	8	7	6	5	4	3	2	1	1	2	3	4	5	6	7	8
Probing Pocket Depth																
Mobility																
Furcation																
CAL																

- i) Pathological migration :
- ii) Mucogingival problems :


PRINCIPAL
Al-Badar Rural Dental College
& Hospital, KALABURAGI

- i) Pathological migration :
- ii) Mucogingival problems :

Gingival recession $\approx$ 2mm

PROVISIONAL DIAGNOSIS Chronic generalized gingivitis $\approx$
localized periodontitis

INVESTIGATIONS :

- 1) Hematology & Other
- 2) Radiographic :- IOPA
OPG

FINAL DIAGNOSIS Chronic generalized marginal gingivitis $\approx$
localized periodontitis

ETIOLOGY - Local Factor :- Plaque, calculus, mobility -
Systemic factor :-

PROGNOSIS

- i) Overall Good
- ii) Individual Pair $\approx$ 31, 41, 42

TENTATIVE TREATMENT PLAN :

Emergency treatment (if any)

PHASE I : (Etio-trophic Phase)

Scaling & root planing

PHASE II : (Surgical phase)

Pocket reduct procedure
Regenerative procedure
Root coverage procedure
Splinting

PHASE III : : (Restorative phase)

PHASE IV : (Maintenance phase)

Recall after 2-3 months.

Summary

Now is the male pt by name. Nikhil of age 33yr. C/o pain in lower front region of jaw since last on clinical exam. It is diagnosed as acute localized periodontal pocket & CAL. The P/O is chronic generalized marginal gingivitis & localized periodontitis.

Remarks by the teacher



PRINCIPAL
Al-Badar Rural Dental College
& Hospital, KALABURAGI



Signature of Staff

**AL-BADAR DENTAL COLLEGE & HOSPITAL,
KALABURAGI**

**DEPARTMENT OF ORTHODONTICS AND DENTOFACIAL
ORTHOPAEDICS**

**CONSPECTUS ON
'CAMP ACTIVITIES'
2016-2021**



S. J. S. S.
PRINCIPAL
Al-Badar Dental College
& Hospital, GULBARGA

1 | Page

Al- Badar Dental College and Hospital, Gulbarga
Department of Orthodontics

Outreach Activities 2016-21

Sl. No.	Date	Place	Page No.
1.	26-09-2016	Shetty Engineering College, Gulbarga	03
2.	18.09.2018	Dr. Syed Rahmatullah College of Pharmaceuticals, Gulbarga	03
3.	24.09.2018	Luqman College of Pharmacy, Gulbarga	04
4.	26.09.2018	Al-Badar B.ED college, Gulbarga	04
5.	29.09.2018	Appa Institute of technology, Gulbarga	05
6.	02.10.2018	AOSR College of Pharmacy, Gulbarga	05
7.	06.10.2018	Al-Qamar Nursing College, Gulbarga	06
8.	11.10.2018	MAM PU College of Science, Gulbarga	06
9.	15.10.2018	National Public School, Gulbarga	07
10.	18.10.2018	Al-Ameen Girls High School, Gulbarga	07
11.	14.10.2019	Al-Ameen Girls High School, Gulbarga	08
12.	15.10.2019	Al-Badar B.ED college, Gulbarga	08
13.	16.10.2019	AOSR College of Pharmacy, Gulbarga	09
14.	17.10.2019	MAM PU College of Science, Gulbarga	09
15.	23.10.2019	Al-Qamar Nursing College, Gulbarga	10
16.	18.11.2021	DSR college Of Pharmacy	10


PRINCIPAL
Al-Badar Rural Dental College
& Hospital, GULBARGA

Shetty Engineering college

Date:26.09.2016



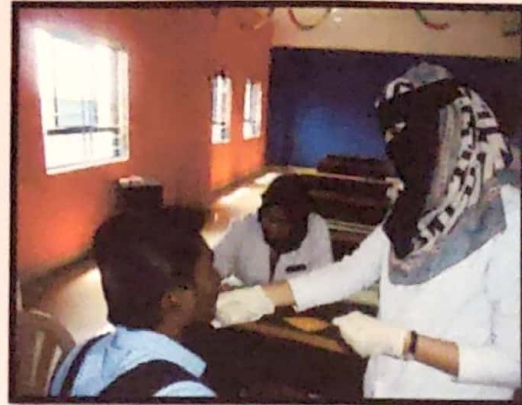

- ♣ **Camp venue:** Shetty Engineering college, Kalaburagi
- ♣ **Camp date:** 26.09.2016
- ♣ **Staff attended:** Dr.Mahesh Hiregoudar, Dr Safiya Sana, Dr. Laeque Bangi, Dr. Aditya G rao, Dr. Mohammed Abdullah
- ♣ **PG's attended:** Dr. Mujtaba
- ♣ **Interns attended:** 05

Rahmatullah clg-pharmaceutical

Date:18.09.2018



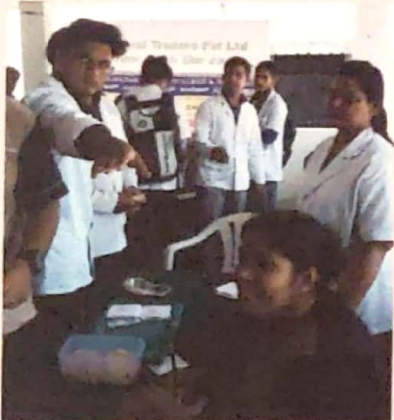

- ♣ **Camp venue:** Rahmatullah college of pharmaceutical sciences, Gulbarga
- ♣ **Camp date:** 18.09.2018
- ♣ **Staff attended:** Dr. Safiya Sana, Dr. Laeque Bangi, Dr. Asma Fatima
- ♣ **PG's attended:** Dr. Feroze, Dr. Hassan, Dr. Fareed, Dr. Sujeeth
- ♣ **Interns attended:** 03
- ♣ **Total no.of patients screened:** 79

S. Sana
PRINCIPAL

Al-Badar Rural Dental College
& Hospital, GULBARGA

3 | Page

Luqman College of Pharmacy, Gulbarga

Date: 24.09.2018



- ♣ **Camp venue:** Luqman college of Pharmacy, Gulbarga
- ♣ **Camp date:** 24.09.2018
- ♣ **Staff attended:** Dr. Chandrika, Dr. Asma, Dr. Laeque
- ♣ **PG's attended:** Dr. Manjunath, Dr. Adil, Dr. Ferose, Dr. Rony
- ♣ **Interns attended:** 02
- ♣ **Total no. of patients screened:** 117

Al-Badar B.ED college

Date: 26.09.2018



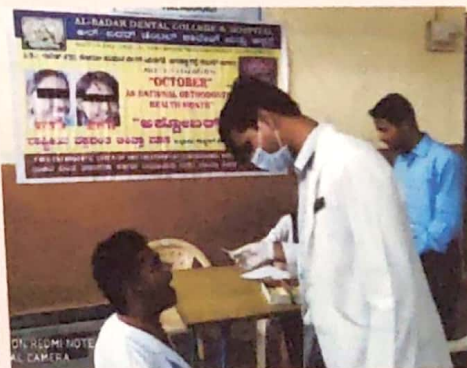

- ♣ **Camp venue:** Al-Badar B.ED college, Gulbarga
- ♣ **Camp date:** 26.09.2018
- ♣ **Staff attended:** Dr. Chandrika, Dr. Safiya Sana, Dr. Laeque, Dr. Avinash
- ♣ **PG's attended:** Dr. Sudheer, Dr. Aftab, Dr. Archana, Dr. Manjunath
- ♣ **Interns attended:** 03
- ♣ **Total no. of patients screened:** 94

3/30/2018
PRINCIPAL
Al-Badar Rural Dental College
& Hospital, GULBARGA

AIET, Gulbarga

Date:29.09.2018



- ♣ **Camp venue:** Appa Institute of Technology
- ♣ **Camp date:** 29.09.2018
- ♣ **Staff attended:** Dr. Avinash, Dr. Ayub, Dr. Laeque, Dr. Asma
- ♣ **PG's attended:** Dr. Rony, Dr. Fareed, Dr. Feroze
- ♣ **Interns attended:** 04
- ♣ **Total no.of patients screened:**67

AOSR college of Pharmacy

Date:02.10.2018



- ♣ **Camp venue:** AOSR college of Pharmacy, Gulbarga
- ♣ **Camp date:**02.10.2018
- ♣ **Staff attended:** Dr. AvinashKumar, Dr. Sana
- ♣ **PG's attended:** Dr. Rekha, Dr. Kamla, Dr. Praveen
- ♣ **Interns attended:**02
- ♣ **Total no.of patients screened:**81

Dr. Sana
PRINCIPAL

**Al-Badar Rural Dental College
& Hospital, GULBARGA**

5 | Page

AOSRCollege of Pharmacy

Date: 16.10.2019



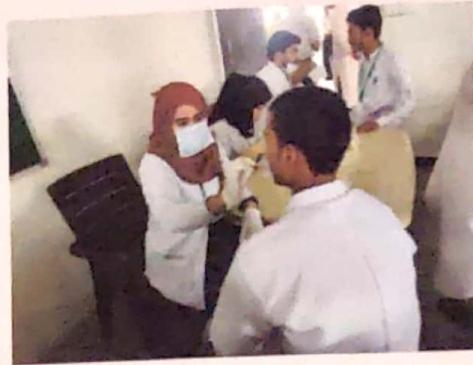

- ♣ **Camp venue:** AOSR College of Pharmacy, Gulbarga
- ♣ **Camp date:** 16.10.2019
- ♣ **Staff attended:** Dr. Sayeeda Lqueque, Dr. Arshiya, Dr. Sangeeta
- ♣ **PG's attended:** Dr. Gulafshan, Dr. Revati, Dr. Anas, Dr. Manjunath, Dr. Feroz
- ♣ **Interns attended:** 03

MAM PU college, GLB

Date: 17.10.2019



- ♣ **Camp venue:** MAM PU College of Science, Gulbarga
- ♣ **Camp date:** 17.10.2019
- ♣ **Staff attended:** Dr. Chandrika, Dr. DR. Sayeeda Laeque
- ♣ **PG's attended:** Dr. Sudheer, Dr. Hassan, Dr. Adil, Dr. Martin, Dr. Nehal
- ♣ **Interns attended:** 02
- ♣ **Total no. of patients screened:** 126

Signature
PRINCIPAL

Al-Badar Rural Dental College
& Hospital, GULBARGA

9 | Page

Al-Qamar Nursing college

Date: 06.10.2018



- ♣ **Camp venue:** Al-Qamar Nursing college, Gulbarga
- ♣ **Camp date:** 06.10.2018
- ♣ **Staff attended:** DR. Asma Fatima, Dr. Mahesh Hiregoudar, Dr. Abdulla
- ♣ **PG's attended:** Dr. Praveen, Dr. Fareed, Dr. Manjunath
- ♣ **Interns attended:** 03
- ♣ **Total no. of patients screened:** 74

MAM College of Pharmacy, Gulbarga

Date: 11.10.2018



- ♣ **Camp venue:** MAM College of Pharmacy, Gulbarga
- ♣ **Camp date:** 11.10.2018
- ♣ **Staff attended:** Dr. Sayeeda Laeque, Dr. Sangeeta, Dr. Arshiya, Dr. Mansi
- ♣ **PG's attended:** Dr. Fareed, Dr. Aftab, Dr. Rony
- ♣ **Interns attended:** 04

S. S. S.
PRINCIPAL

**Al-Badar Rural Dental College
& Hospital, GULBARGA**

National Public School, GLB

Date: 15.10.2018



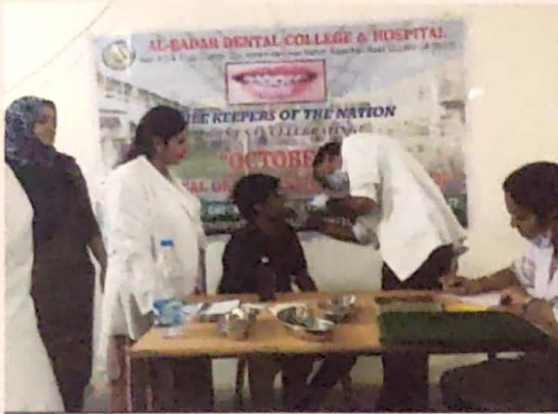

- ♣ **Camp venue:** National Public School, Gulbarga
- ♣ **Camp date:** 15.10.2018
- ♣ **Staff attended:** Dr. Mahesh Hiregoudar, Dr. Avinash Kumar
- ♣ **PG's attended:** Dr. Mujtaba, Dr. Praveen
- ♣ **Interns attended:** 05
- ♣ **Total no. of patients screened:** 112

Al-Ameen Girls High school

Date: 18.10.2018



- ♣ **Camp venue:** Al-Ameen girls High School, Gulbarga
- ♣ **Camp date:** 18.10.2018
- ♣ **Staff attended:** Dr. Arshad, Dr. Avinash, Dr. Laeque, Dr. Asma, Dr. Sangeeta
- ♣ **PG's attended:** Dr. Anas, Dr. Revati, Dr. Gulafshan, Dr. Manjunath
- ♣ **Interns attended:** 04

Signature
PRINCIPAL
Al-Badar Rural Dental College
& Hospital, GULBARGA

Al-Ameen Girls High

Date: 14.10.2019



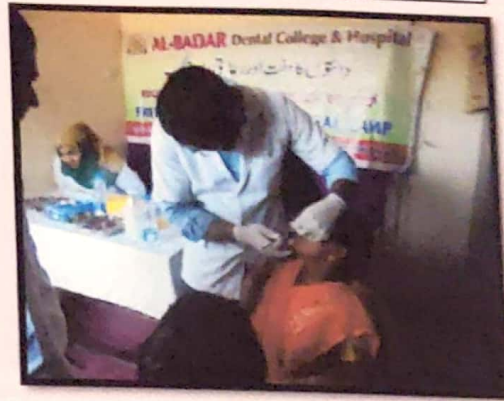

- ♣ **Camp venue:** Al-Ameen Girls High, Gulbarga
- ♣ **Camp date:** 14.10.2019
- ♣ **Staff attended:** Dr. Avinash, Dr. Fazal, Dr. Sangeeta
- ♣ **PG's attended:** Dr. Anas, Dr. Revati, Dr. Manjunath, Dr. Feroze, Dr. Gulafshan
- ♣ **Interns attended:** 02
- ♣ **Total no. of patients screened:** 71

Al-Badar B.ED college, Gulbarga

Date: 15.10.2019



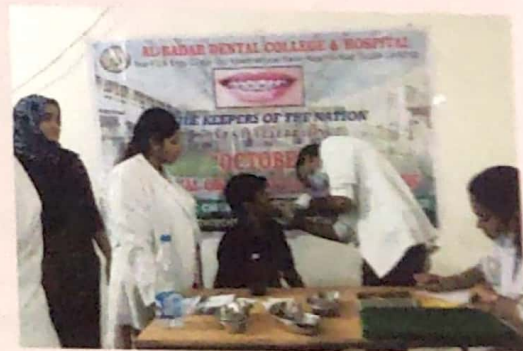

- ♣ **Camp venue:** AL-Badar B.ED College, Gulbarga
- ♣ **Camp date:** 15.10.2019
- ♣ **Staff attended:** Dr. Safiya Sana, Dr. Asma Fatima, Dr. Sayeeda Laeque
- ♣ **PG's attended:** Dr. Sudheer, Dr. Hasan, Dr. Adil, Dr. Martin, Dr. Nehal
- ♣ **Interns attended:** 03
- ♣ **Total no. of patients screened:** 93

S. Sana
PRINCIPAL

**Al-Badar Rural Dental College
& Hospital, GULBARGA**

Al-Qamar Nursing College

Date: 23.10.2019



- ♣ Camp venue: Al-Qamar Nursing College
- ♣ Camp date: 23.10.2019
- ♣ Staff attended: Dr. Safiya Sana, Dr. Sayeeda Laeque Dr. Asma
- ♣ Interns attended: 02
- ♣ Total no. of patients screened: 31

DSR Pharmacy College, Gulbarga

Date: 18.11.2021



- ♣ Camp venue: DSR Pharmacy College, Gulbarga
- ♣ Camp date: 18.11.2021
- ♣ Staff attended: Dr. Sayeeda Laeque, Dr. Asma Fatima, Dr. Fareed
- ♣ PG's attended: Dr. Priyanka, DR. Shibu, Dr. Haroon
- ♣ Interns attended: 01
- ♣ Total no. of patients screened: 164

S. Sana

PRINCIPAL

Al-Badar Rural Dental College
& Hospital, GULBARGA

10 | Page

DEPARTMENT OF PERIODONTICS

CASE RECORD

PG Student's Name :

QP No. :

Patient name :

Diagnosis :



PRINCIPAL
Al-Badar Rural Dental College
& Hospital, KALABURAGI

PG student signature

Staff Signature

HOD Signature

Name :

Q.P. No.:

Age :

Date :

Sex :

Phone No.:

Occupation :

Address:

Chief Complaint :

History of Present illness :

Past Dental History :

Medical History :

Family History :

Personal History :

Adverse Habits :

Pan chewing :

Smoking :

Alcohol :

Bruxism :

Others :

Oral Hygiene Habits :

Type of Brush

Dentifrice :

Frequency :

Technique :

Others :

Dietary Habits :

Adverse Habits:

1. Stature :

2. Gait :

3. Build :

4. Nourishment :

5. Others :


PRINCIPAL
Al-Badar Rural Dental College
& Hospital, KALABURAGI

Extraoral Examinations :

Symmetry of Face :

Profile :

Lymph Glands :

TMJ :

Lip Seal :

Intraoral Examination :

Buccal Mucosa :

Labial Mucosa :

Tongue :

Floor of the mouth :

Hard Palate :

Soft Palate :

Oral Hygiene Status :

O. H. I. S. (Green & Vermillion)

Debris Index :

6	1	6

Calculus Index :

6	1	6

Total D.I. Score :

Total C. I. Score :

Total O. H. I. S. Score per person =

Gingival Status :

18 17 16 15 14	13 12 11	21 22 23	24 25 26 27 28
48 47 46 45 44	43 42 41	31 32 33	34 35 36 37 38

Colour :

--	--	--

Signature
PRINCIPAL
Al-Badar Rural Dental College
& Hospital, KALABURAGI

Consistency :



Contour :



Size :



Position :



Surface Texture :



Bleeding on Probing :



Exudation



Periodontal Index Score :

Sum of individual scores

Number of teeth present

Muco-gingival problems :

Recession

Width of Attached Gingive :

Adequate :

Not adequate

Depth of Vestibule :

Shallow

Adequate

Frenal Attachment : Mucosal Attachment :

Gingival Attachment :

Papillary Attachment :

Papilla-penetrating :

Tension Test :

Wasting Disease

- Attrition
- Abrasion
- Erosion
- Abfraction

Occlusal analysis

- Type of malocclusion
- Overjet
- Overbite
- Crossbite
- Open contacts
- Wear patterns
- Fremitus test
- Prematurities

Provisional Diagnosis :

Study Models

Pre-operative :

Post-operative :

PRINCIPAL
Al-Badar Rural Dental College
& Hospital, KALABURAGI

Hard Tissue Examination :

Teeth Present



Teeth Missing



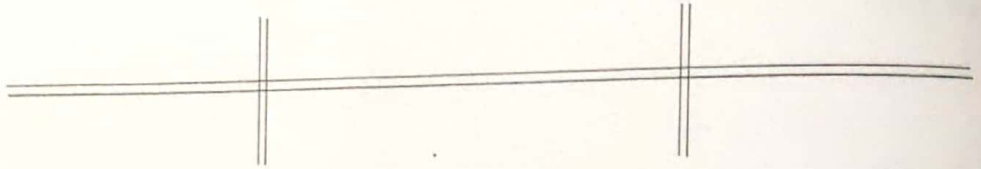

Carious

Extrusion

Overfilling

Plunger cusp

Food Impaction

Hydersensitivity

photographs

pre-operative :

Post-operative :

Roentgenographic findings :

I) IOPA View

Interpretation

II) OPG

Interpretation

III) Others

Laboratory Investigations

I) Blood Analysis :

- | | |
|---------------------|-------------------------|
| 1) RBC Count : | 2) Hb% : |
| 3) Bleeding time : | 4) Clotting time : |
| 5) Platelet Count : | 6) E.S.R. |
| 7) WBC Count : | 8) Differential Count : |
| 9) Others | |


PRINCIPAL
Al-Badar Rural Dental College
& Hospital, KALABURAGI

II) Urine Analysis :

- a) Albumin :
- b) Sugar :
- c) Others :

III) Serological test :

- 1) VDRL
- 2) HEPATITIS B (Australian Antigen)
- 3) HIV TESTING (Triple Dot)

IV) Biopsy :

Final Diagnosis :

Prognosis :

Overall prognosis :

Individual tooth prognosis :

Case Analysis :

Treatment plan :

Emergency phase :

- Extraction :

- Others :


PRINCIPAL
Al-Badar Rural Dental College
& Hospital, KALABURAGI

Phase I – Etiotrophic phase

- O. H. I
- Scaling & Polishing
- Root Planing
- Restoration
- Occlusal therapy
- Provisional splinting

Phase II – Surgical phase

- Gingivectomy / Gingivoplasty
- Flap surgery
- Resective / Regenerative
- Perio-endo procedure
- Others

Phase III – Restorative phase

- Conservative
- Prothodontics
- Orthodontics
- Others

Phase IV – Maintenance phase

TREATMENT PLAN


PRINCIPAL
Al-Badar Rural Dental College
& Hospital, KALABURAGI

SURGICAL ASSESSMENT

Curettage	Flap	Gingivectomy
Gingivoplasty	Osseous	Vestibuloplasty
Frenectomy / Frenotomy	Grafting Soft/Hard	Perio-Endo

PERIODONTAL CHART (Pre-Operative)



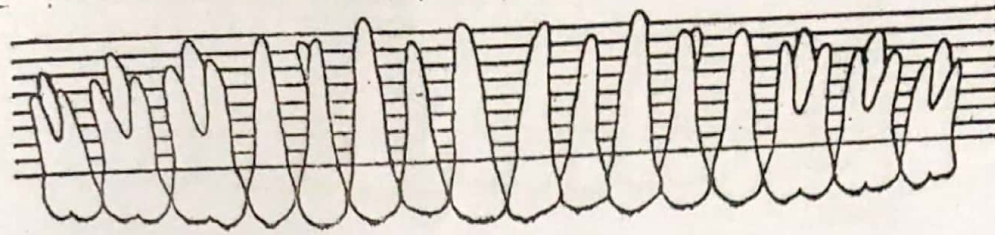

Buccal :



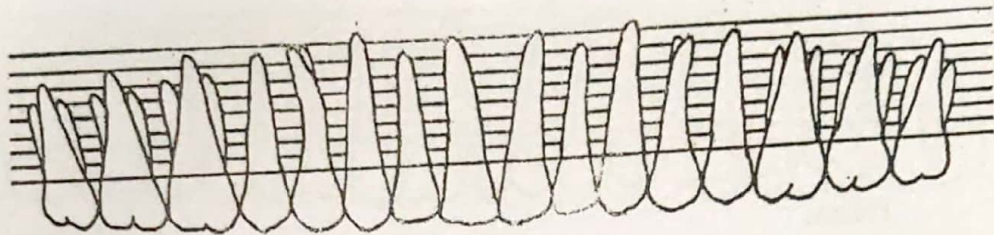

Palatal :



Lingual :



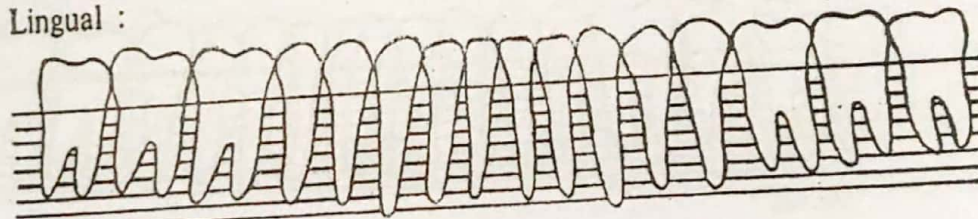

Buccal :



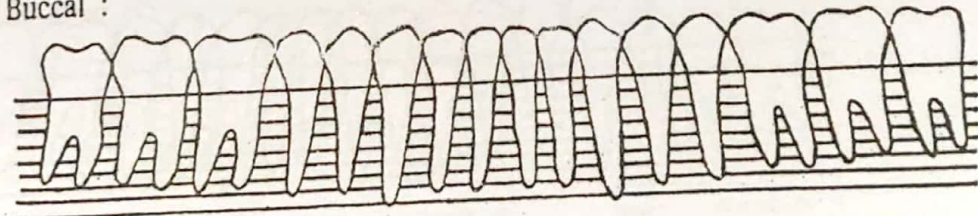

- | | | |
|---------------------------------|-------------------------|--------------------------------|
| 1) Missing teeth - Black; | 6) Food impaction - ▽ | 11) F. G. M. - Red. |
| 2) Impacted - ○ | 7) Caries - ⊙ | 12) Base of the pocket - Blue. |
| 3) Periapical Pathology - □ | 8) Extruded - ↑ ↓ | 13) Abrasion - Yellow. |
| 4) Defective Restoration Def. → | 9) Mobility - 1, 2, 3, | 14) Furcation - Brown |
| 5) Open contact - V | 10) Abnormal Frenum - X | I, II, III, IV |
| | | 15) Migration - Purple |

PRINCIPAL
 Al-Badar Rural Dental College
 & Hospital, KALABURAGI

PERIODONTAL CHART (Post-operative)



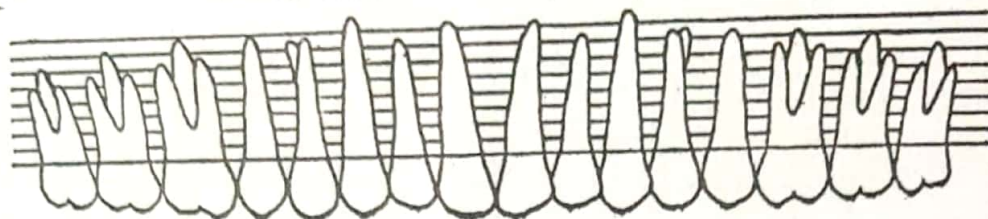

Buccal :



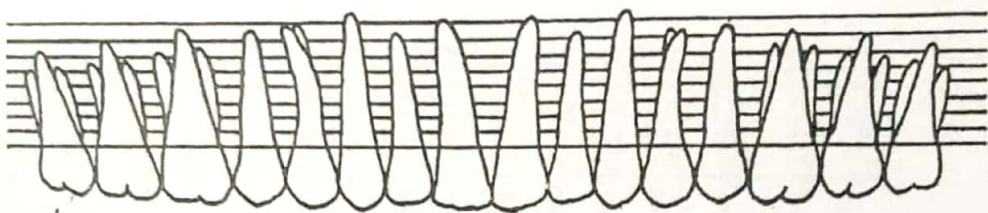

Palatal :



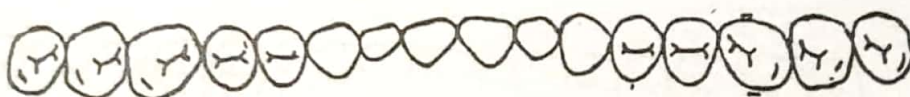

Lingual :

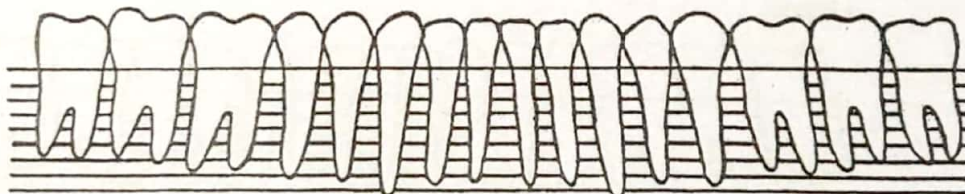

Buccal :

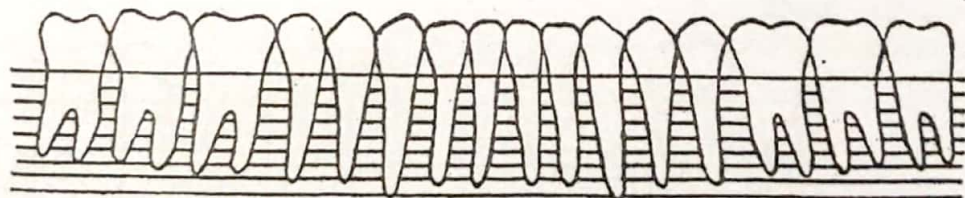

- | | | |
|---------------------------------|-------------------------|--------------------------------|
| 1) Missing teeth - Black; | 6) Food impaction - ▽ | 11) F. G. M. - Red. |
| 2) Impacted - ○ | 7) Caries - ● | 12) Base of the pocket - Blue. |
| 3) Periapical Pathology - □ | 8) Extruded - ↑ ↓ | 13) Abrasion - Yellow. |
| 4) Defective Restoration Def. → | 9) Mobility - 1, 2, 3. | 14) Furcation - Brown |
| 5) Open contact - V | 10) Abnormal Frenum - X | 1, II, III, IV |
| | | 15) Migration - Purple |

PERIODONTAL CHART (Recalls)



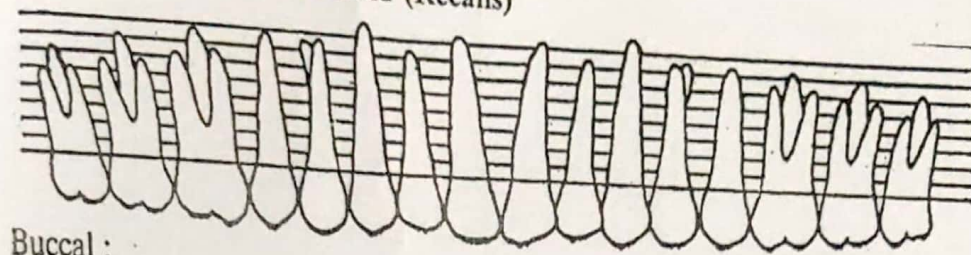

Buccal :



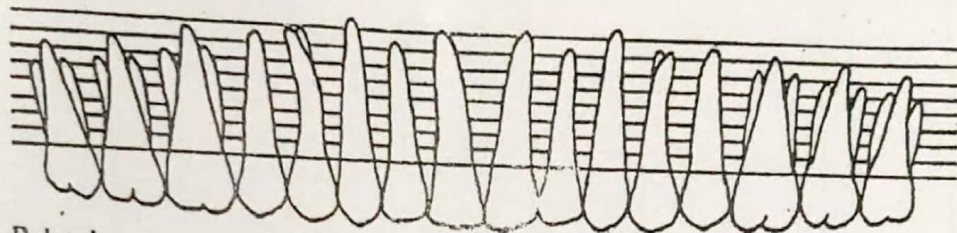

Palatal :



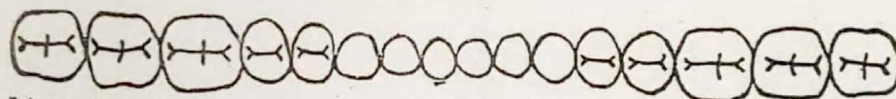

Lingual :



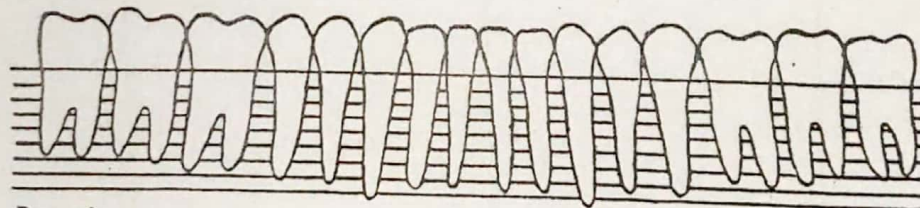

Buccal :



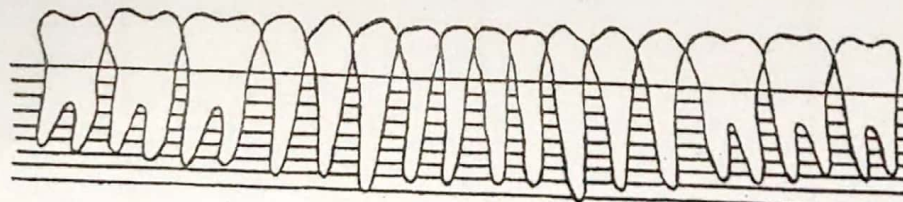

- 1) Missing teeth - Black;
- 2) Impacted - ○
- 3) Periapical Pathology - □
- 4) Defective Restoration Def. →
- 5) Open contact - V

- 6) Food impaction - ∇
- 7) Caries - ●
- 8) Extruded - ↑ ↓
- 9) Mobility - 1, 2, 3,
- 10) Abnormal Frenum - X

- 11) F. G. M. - Red.
- 12) Base of the pocket - Blue.
- 13) Abrasion - Yellow.
- 14) Furcation - Brown
- 1, II, III, IV
- 15) Migration - Purple

S. Sawa
PRINCIPAL
Al-Badar Rural Dental College
& Hospital, KALABURAGI

DATE	WORK DONE	REMARKS	SIGNATURE

POST SURGICAL INSTRUCTIONS


PRINCIPAL
Al-Badar Rural Dental College
& Hospital, KALABURAGI